









What is the diagnosis?

- A. Sebaceous adenoma
- **B**. Granular cell tumor
- C. Glomus tumor
- D. Halo nevus
- E. Eccrine spiradenoma

Halo Nevus

Pearls

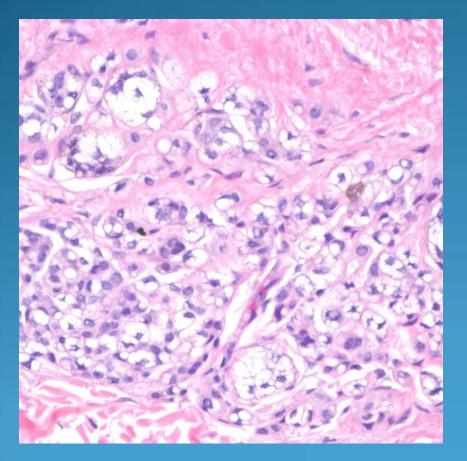

- Melanocytic nevus with clear cytoplasmic features in most of the melanocytes
- May show focal melanin pigmentation
 - Use same criteria to differentiate benign melanocytic nevi from melanoma
 - NOTE: Balloon cell changes may occur in benign to malignant melanocytic proliferations